

Full-arch immediate implantation supported fixed prosthesis

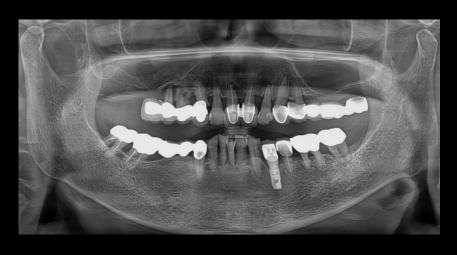

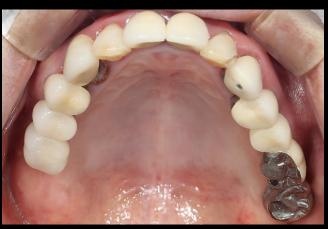

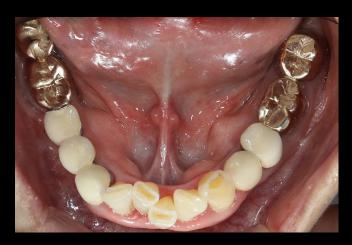

Dr. SM Chung 2022.02.04 (Fri)

Oral exam (2022-01-05)

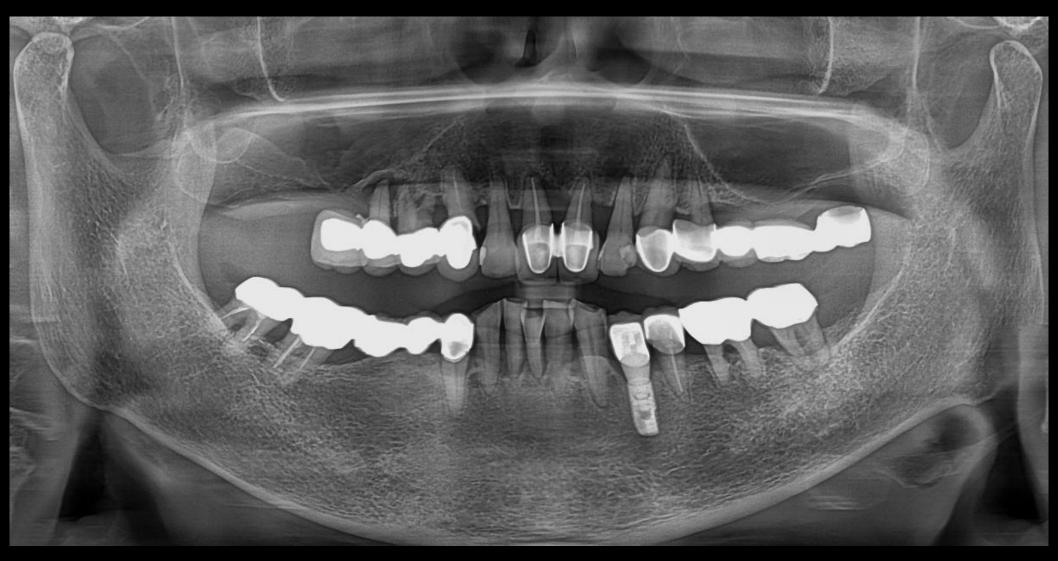

Pre-op (2022-01-05)

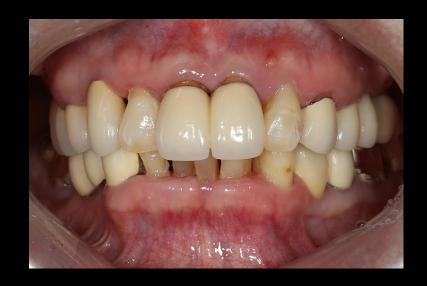

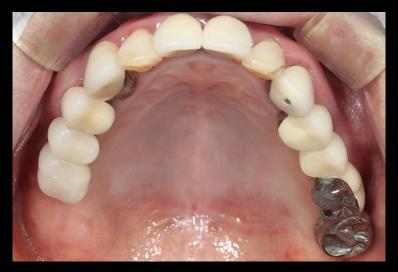

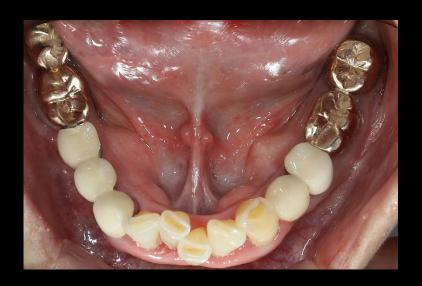

Pre-op (2022-01-05)

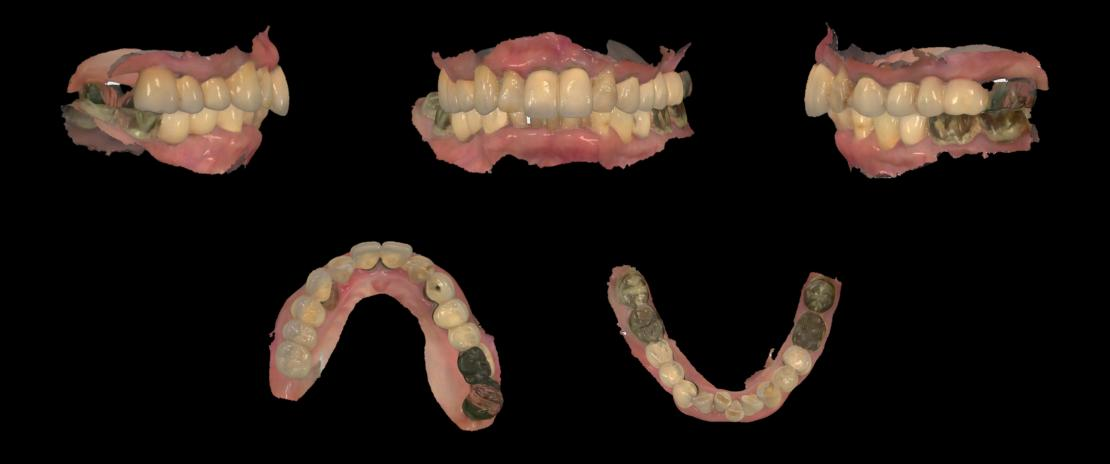

Pre-op

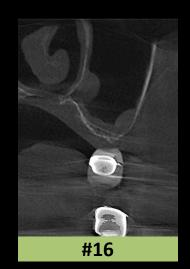

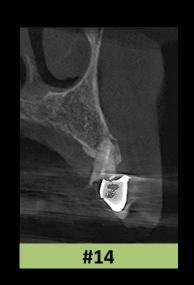

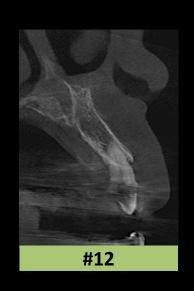

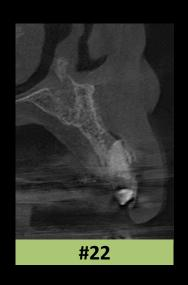

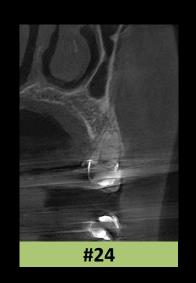

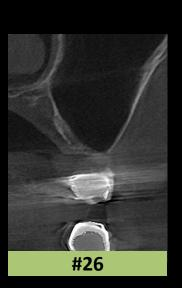

Surgery Plan (#16,14,12,22,24,26)

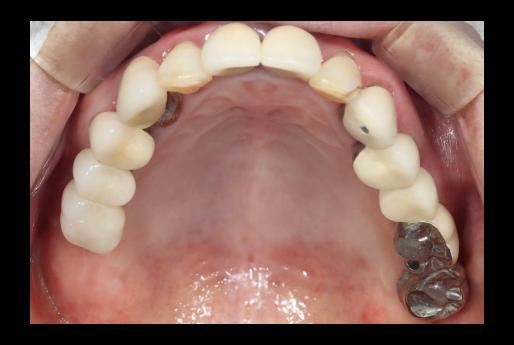

- Extraction of #11,12,13,14,15,21,22,24
- Immediate Implantation on #12,14,22,24 using bright Tissue Level
- Implantation on #16,26 using bright Bone Level with Bilateral Sinus augmentation

bright Tissue Level

For Simplify Surgical Procedure



- Final Drill Only



bright Bone Level

10°, 3.70 mm Deep Connection

- Excellent Joint Stability
- Internal Hex 2.10

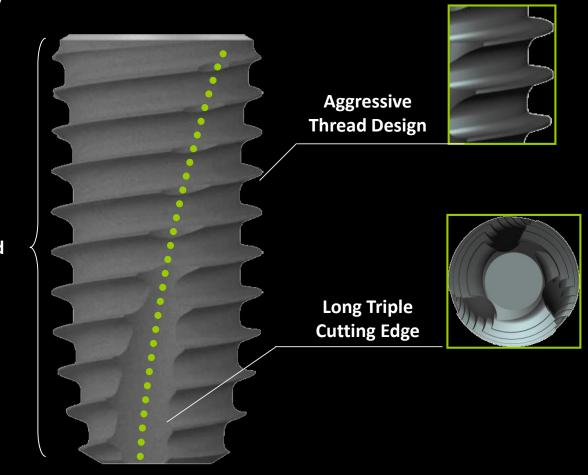

Double thread

Dentium

Sinus Kit: DASK Simple



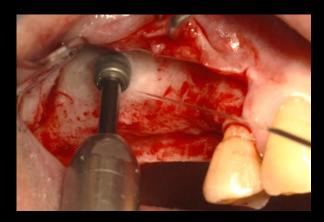

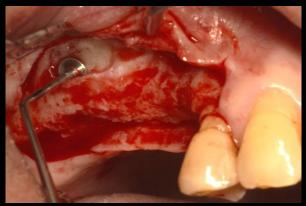



Lateral approach [Thin-out Technique]

: Sinus Perforation

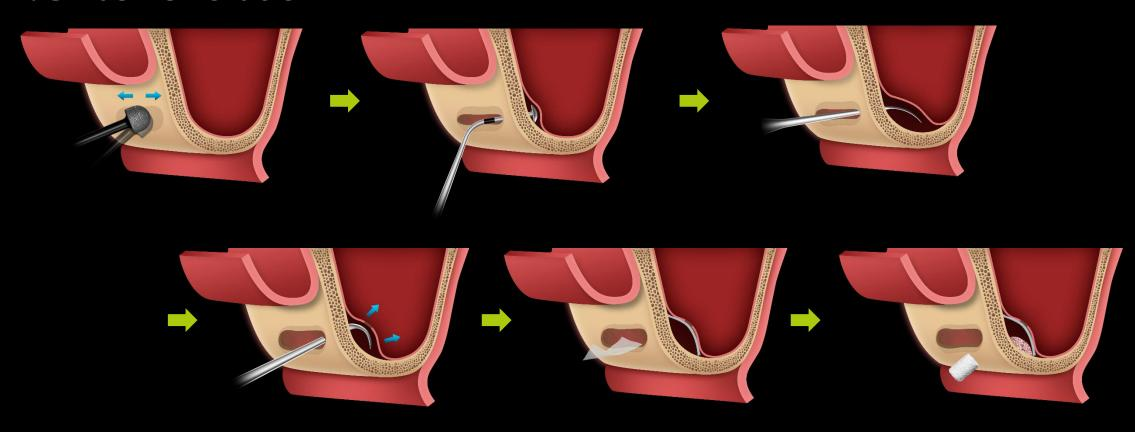

Guided Bone Regeneration

GBR SystemMembrane Pin













